

*Dunning AT-1, rat prostate tumor, untreated control.  
Note anaplastic growth pattern.*



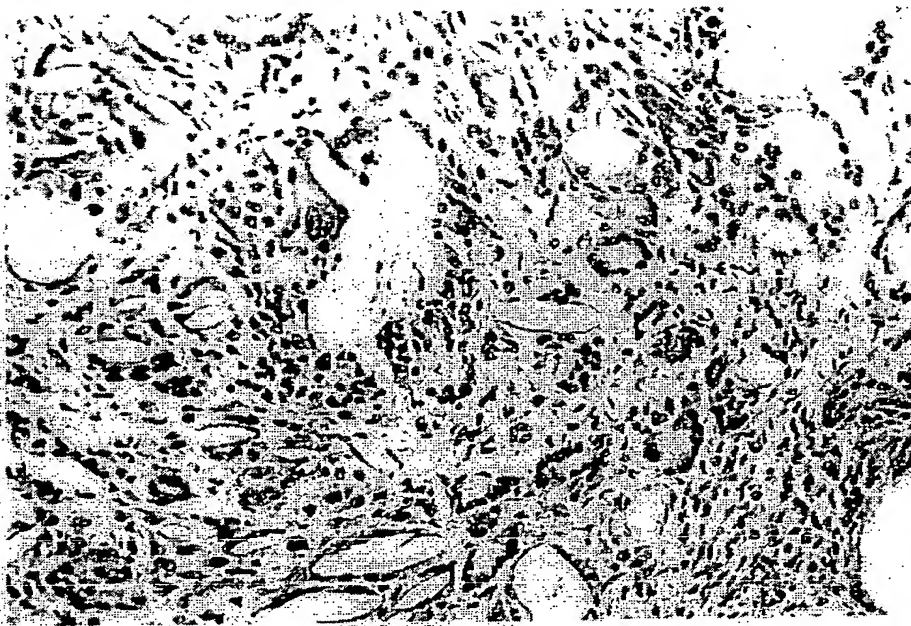

*Dunning AT-1, rat prostate tumor, treated  
with 17alpha-AED + 17beta-AED.  
Note differentiated appearance.*

FIG. 1

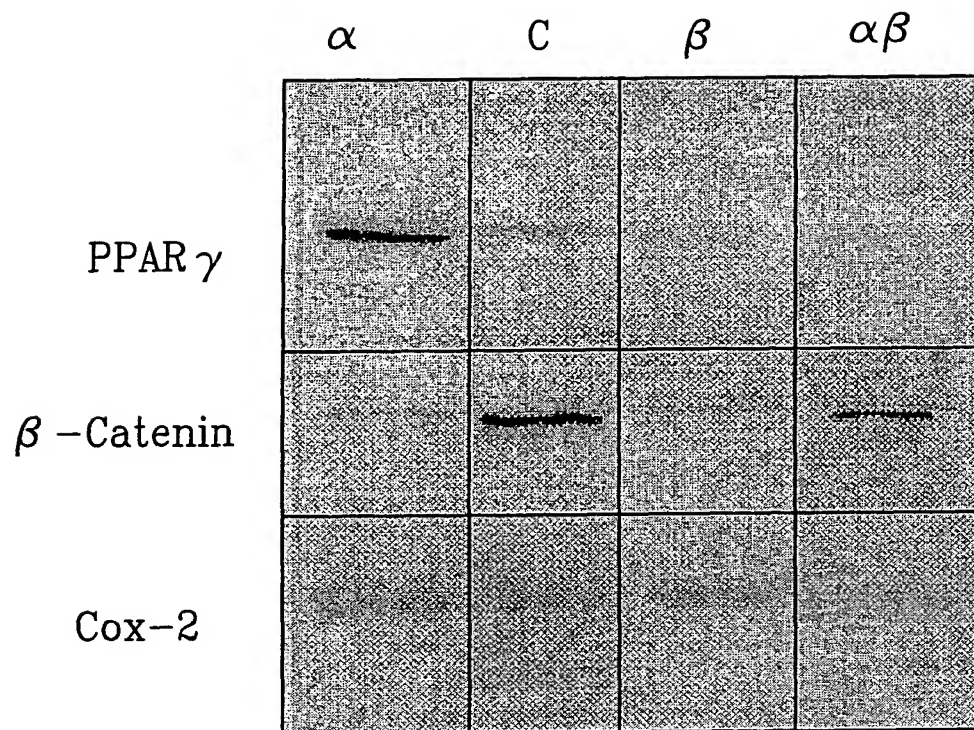

FIG.2

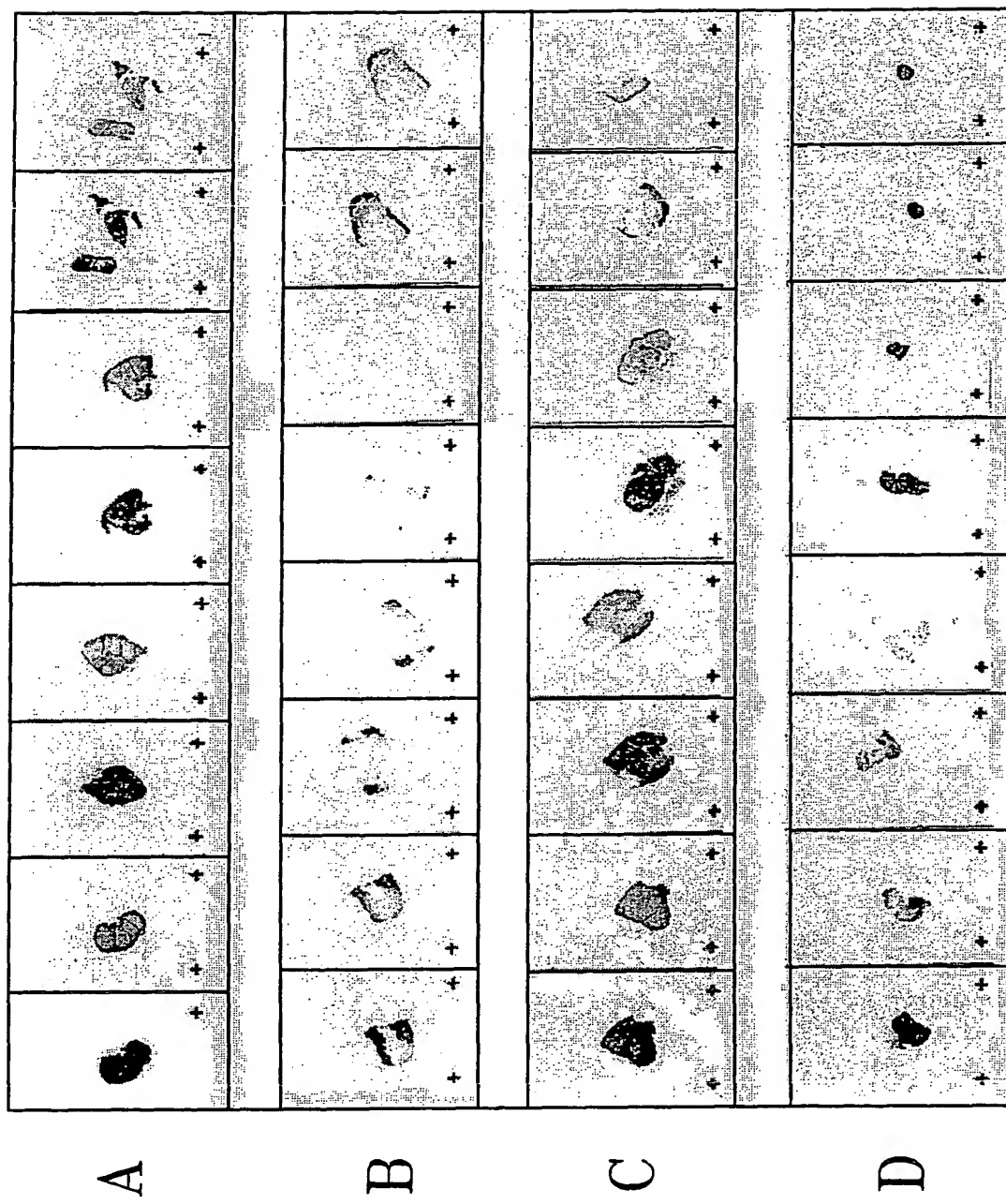

FIG.3

FIG.4



FIG.6

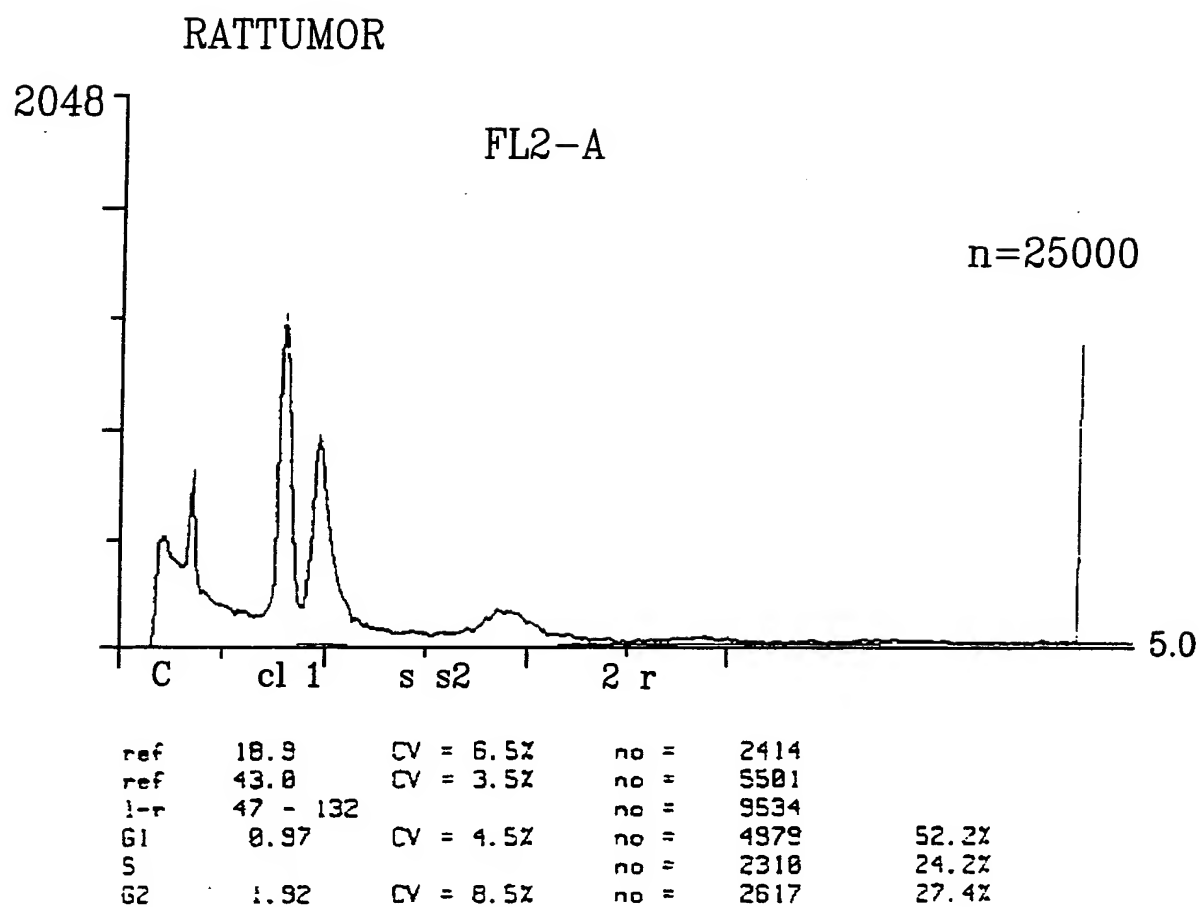

FIG.5(1)

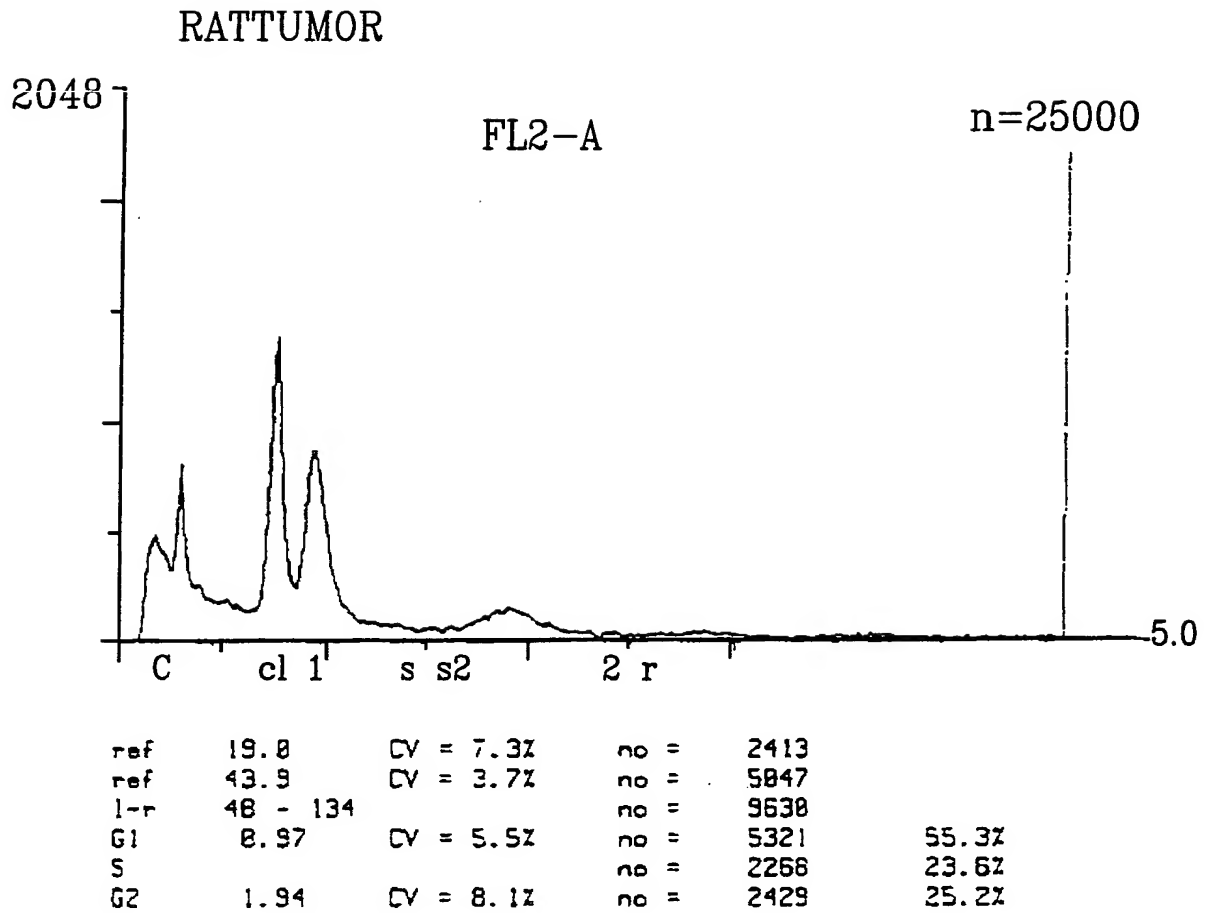

FIG.5(2)

7/12

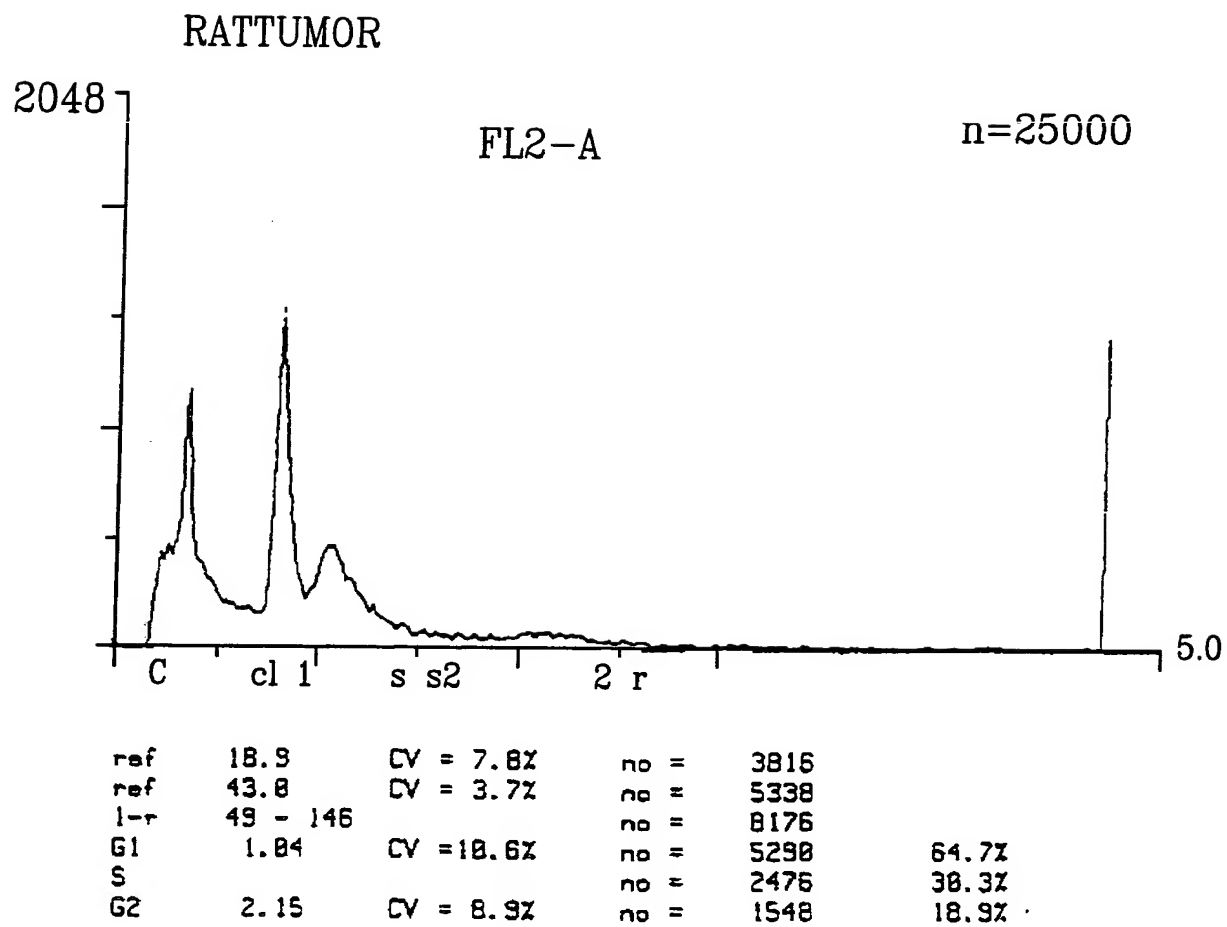

FIG.5(3)

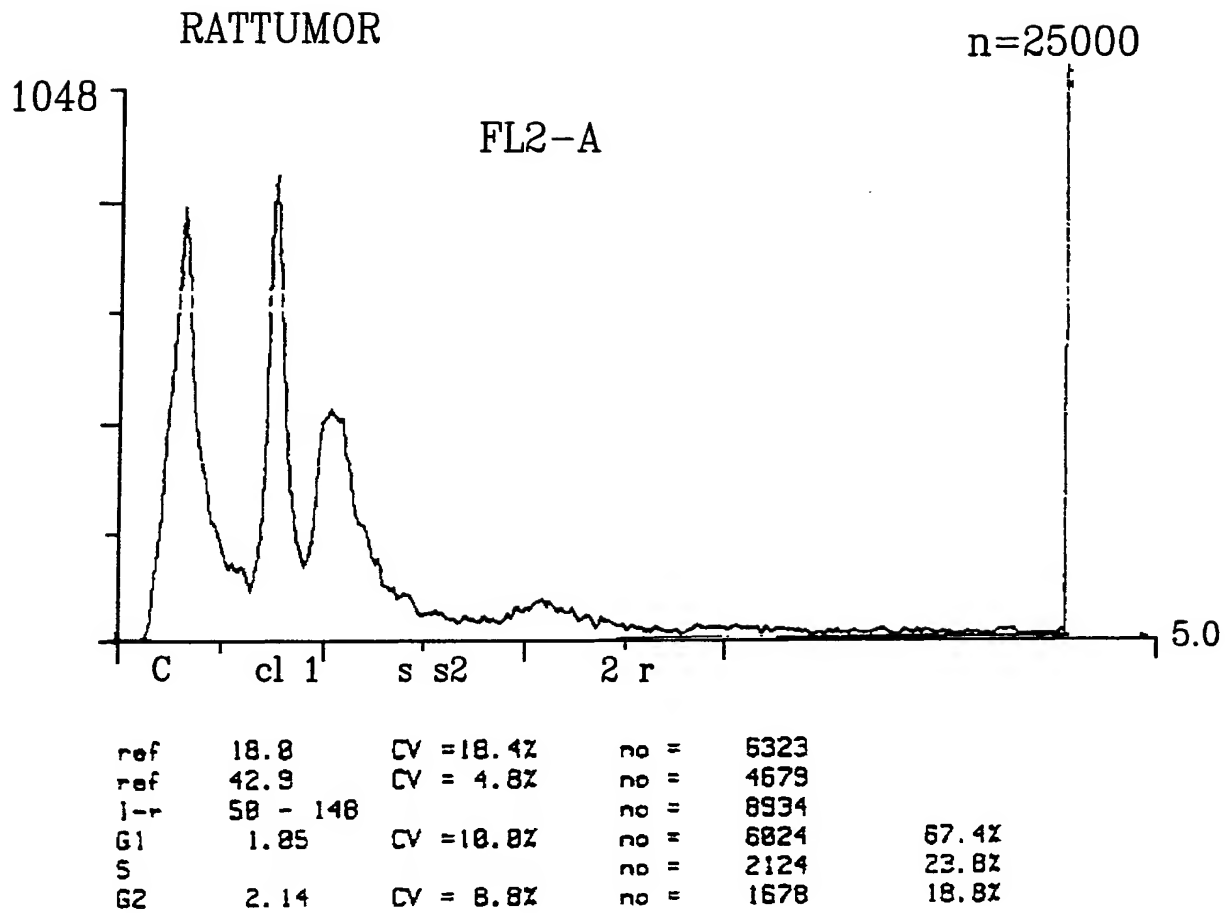

FIG.5(4)



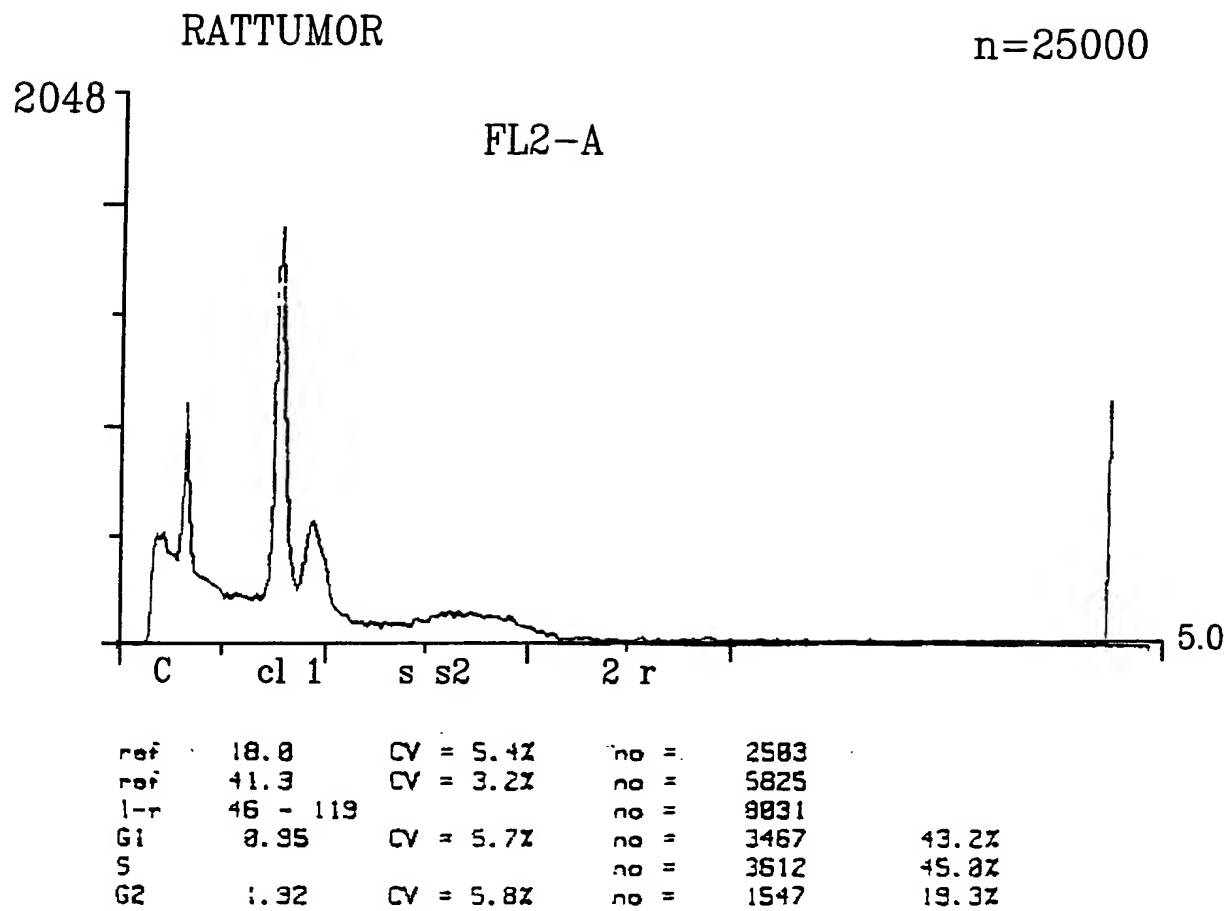

FIG.5(5)

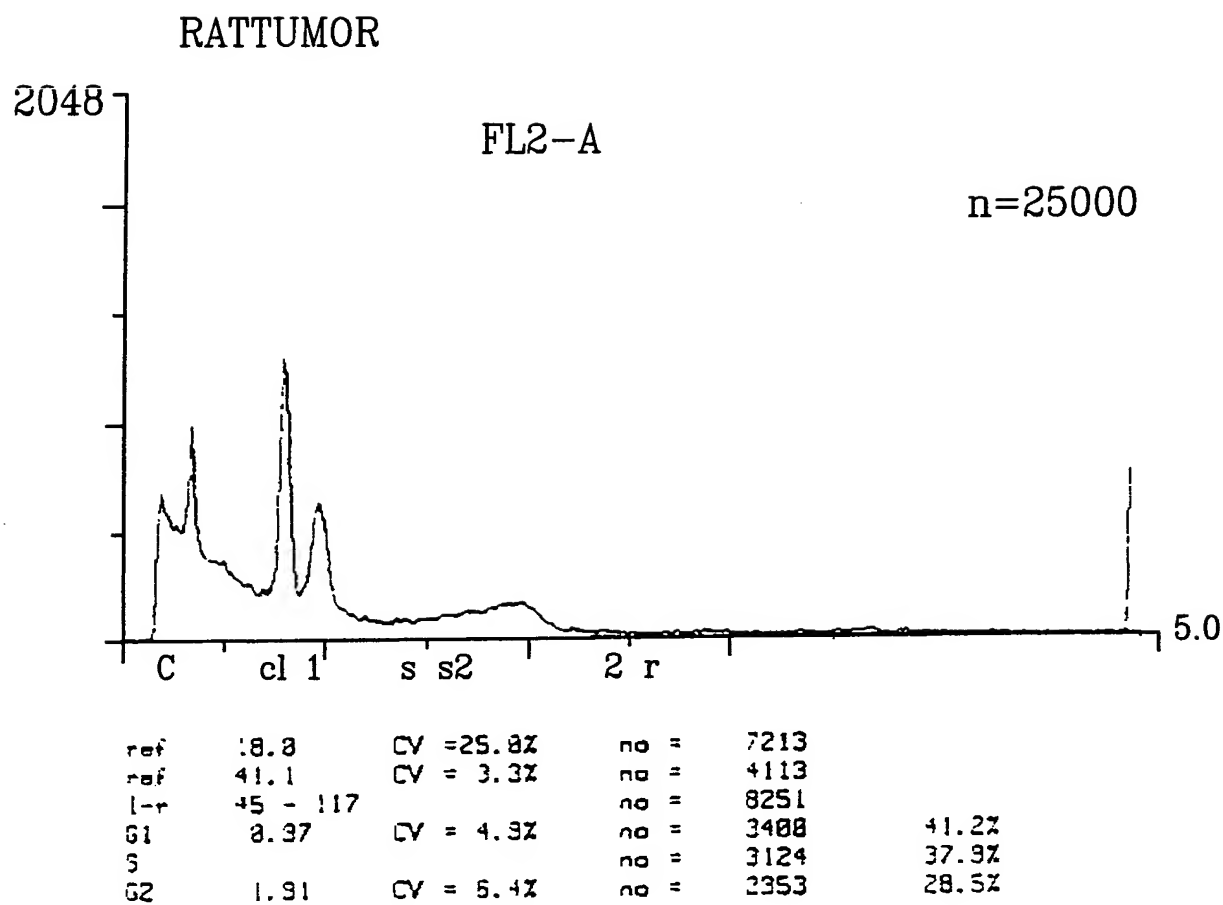

FIG.5(6)

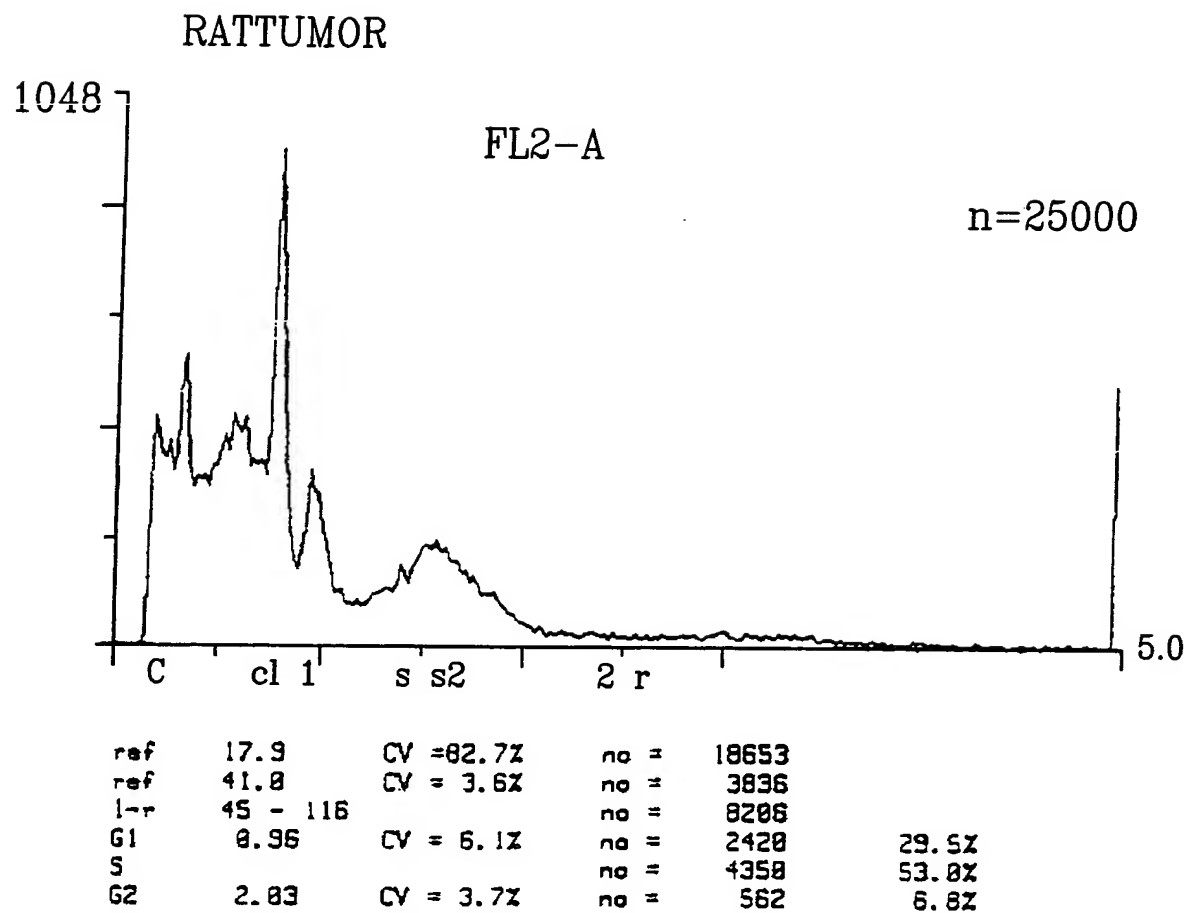

FIG.5(7)

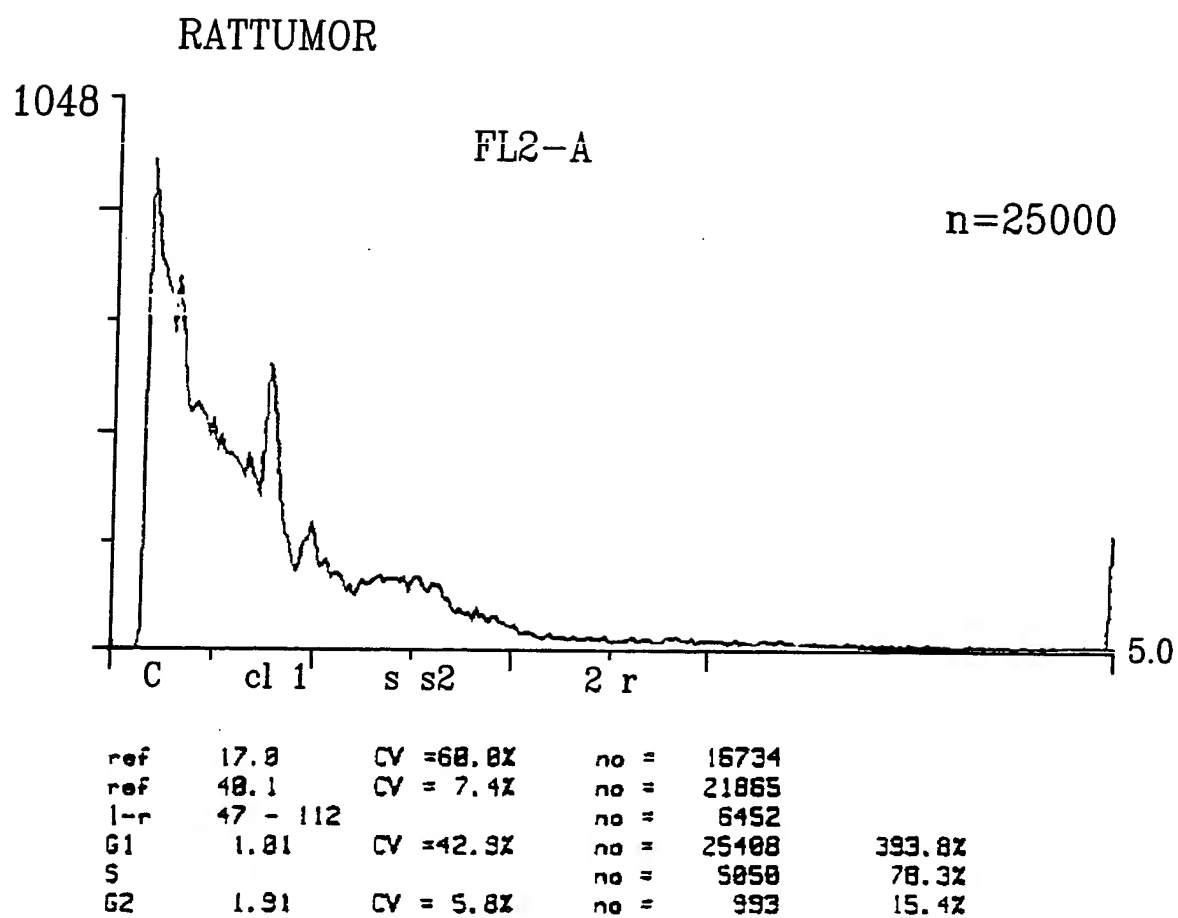

FIG.5(8)